

CREATING SMILES

Pediatric & Special Needs Dentistry



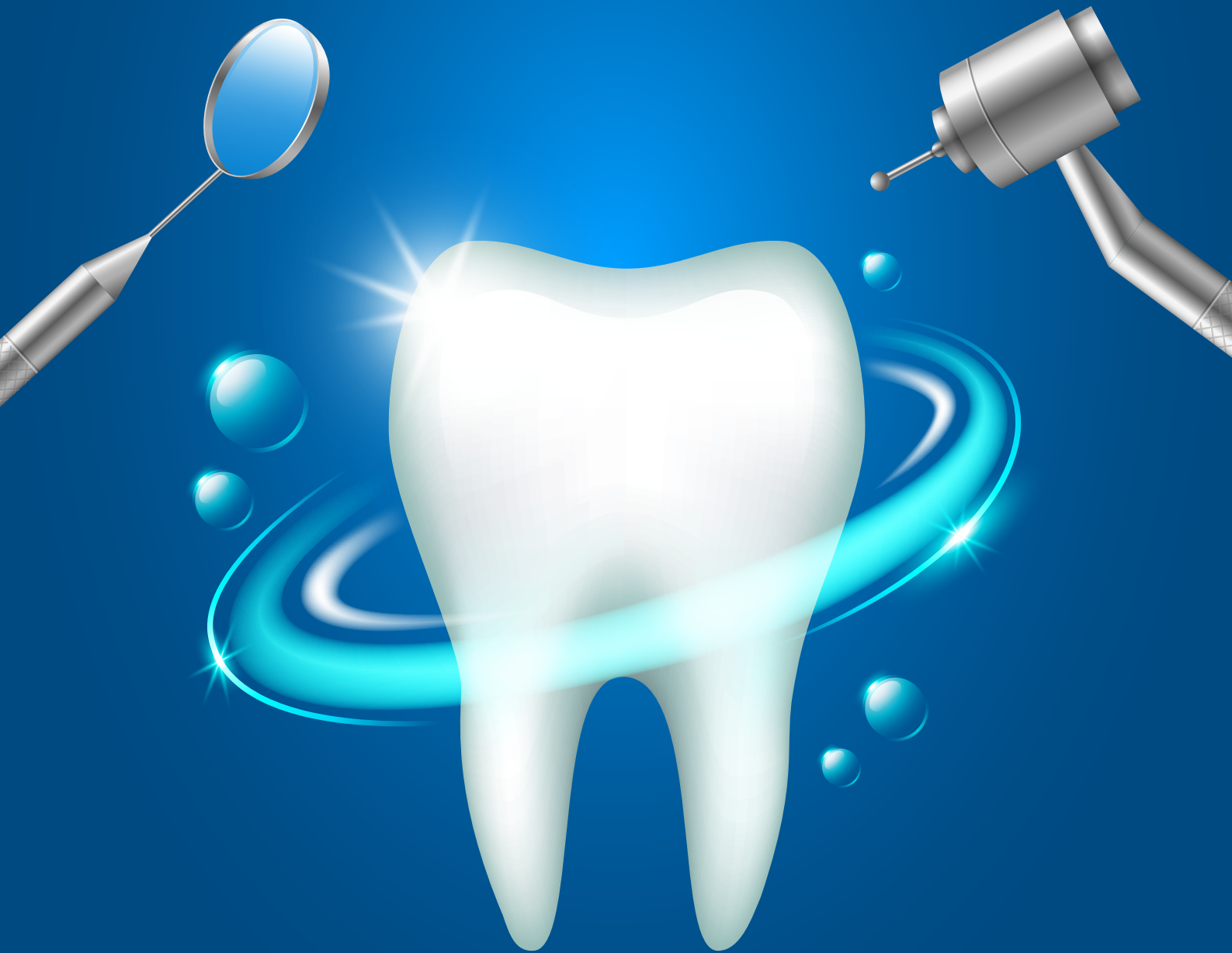

by Dr. Jamsheera Vadakkan

Special Child Dentistry

■ Visually Impaired



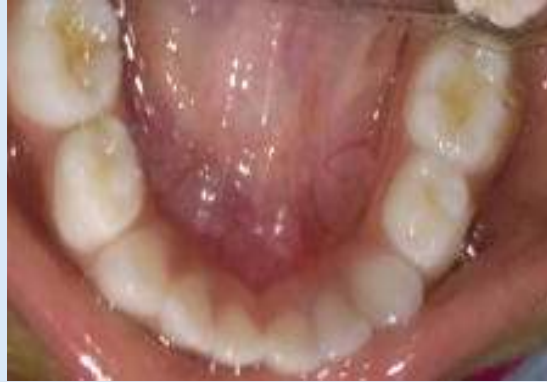

■ Hearing Impaired



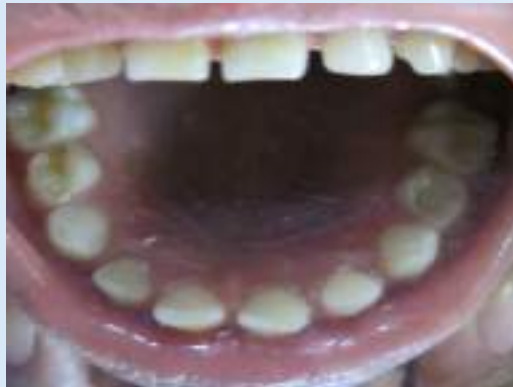

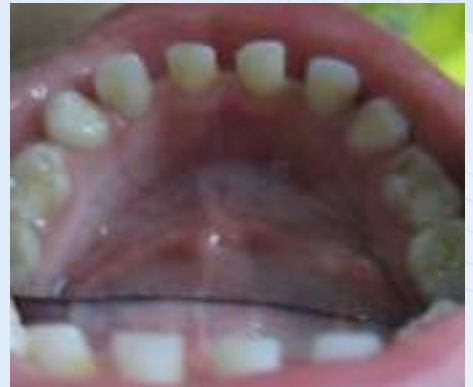

■ Downs syndrome



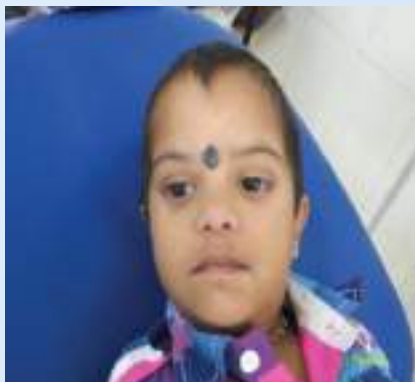

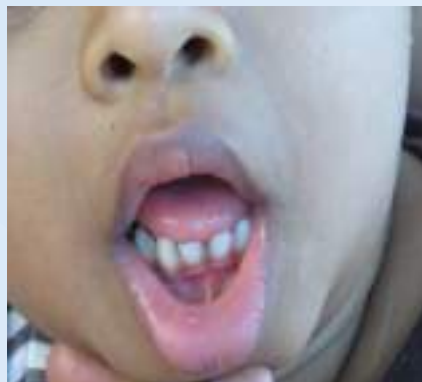

■ Cerebral Palsy



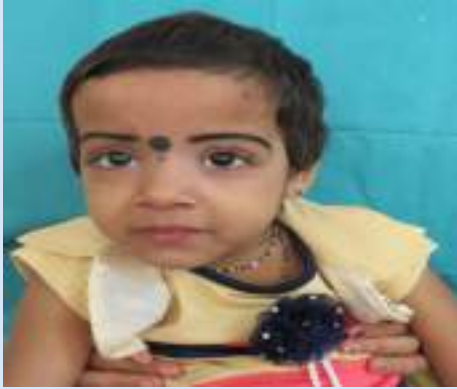

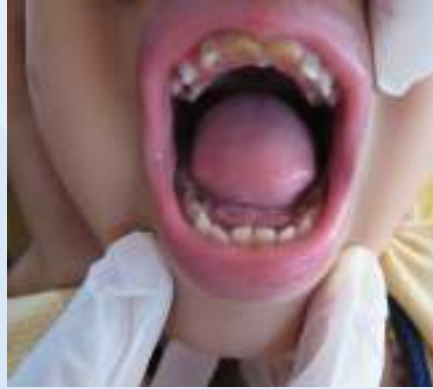

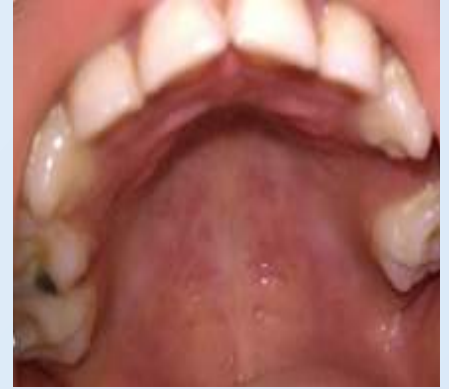

■ Angelman syndrome/Happy puppet syndrome



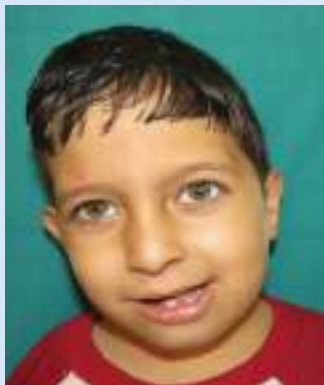

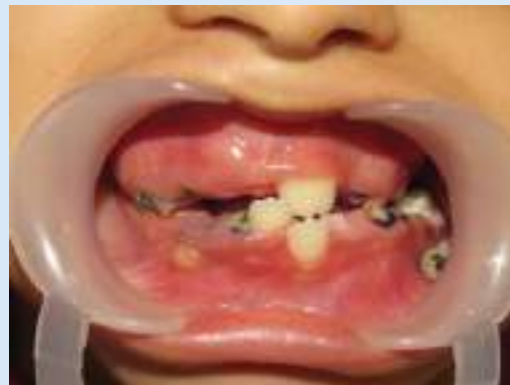

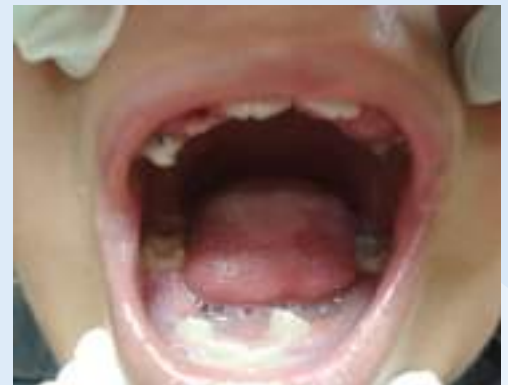

■ Hereditary Ectodermal Dysplasia



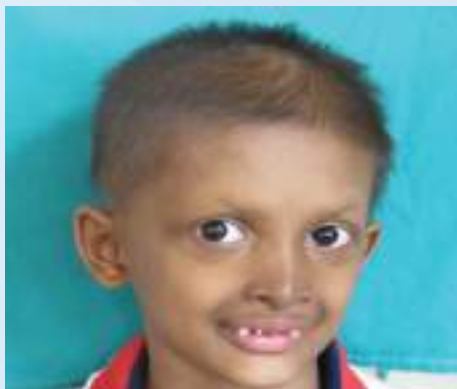

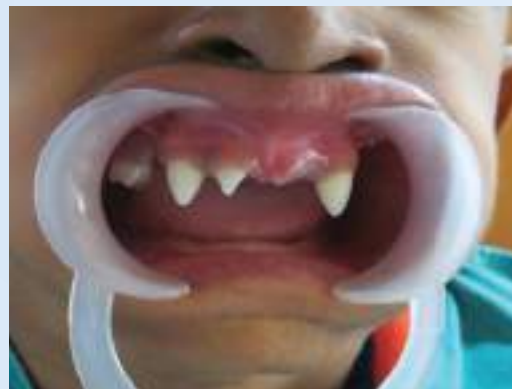

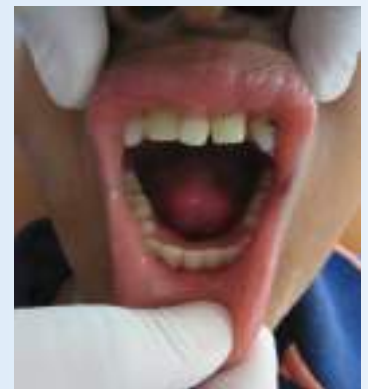

■ Congenital Hypothyroidism



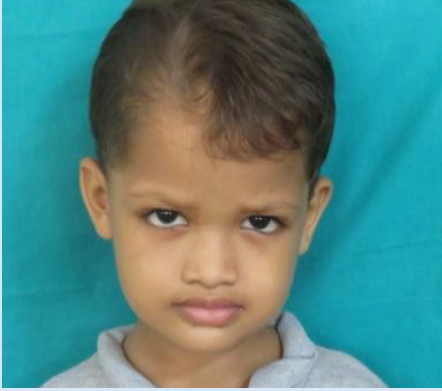

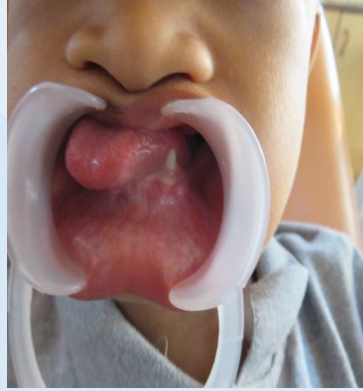

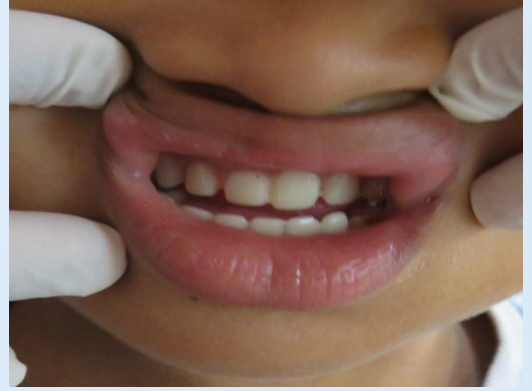

Anterior Restoration

■ Class III Dental Caries



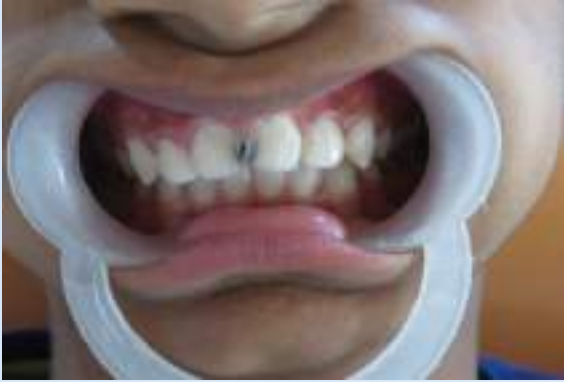

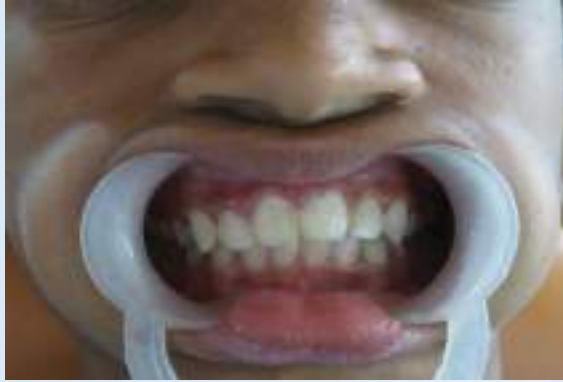

■ ELLIS Class II Anterior teeth fracture



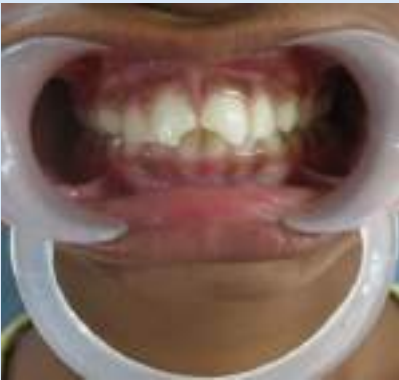

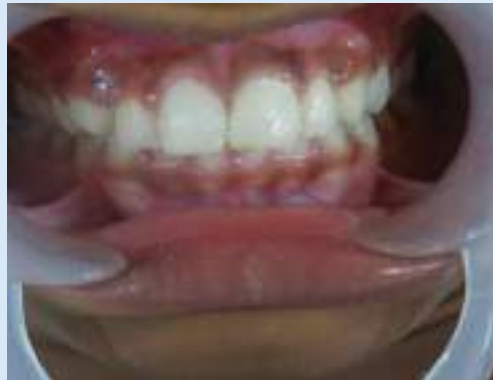

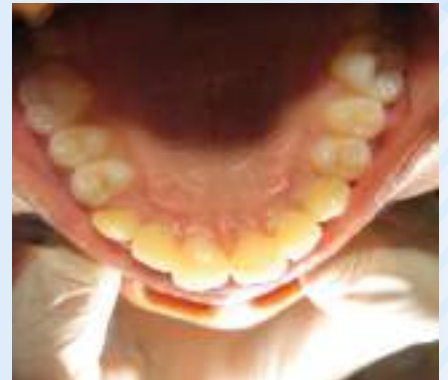

■ Management of Anterior teeth fracture



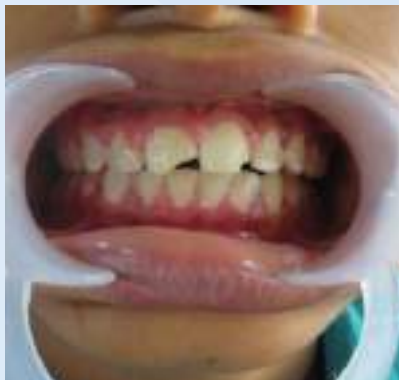

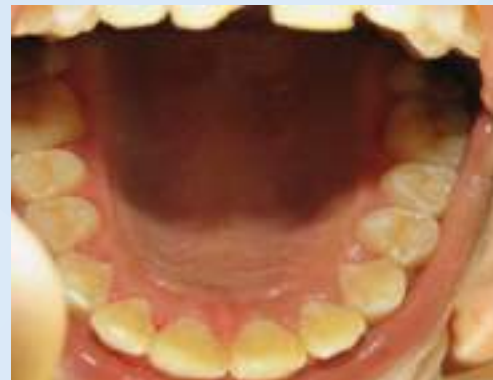

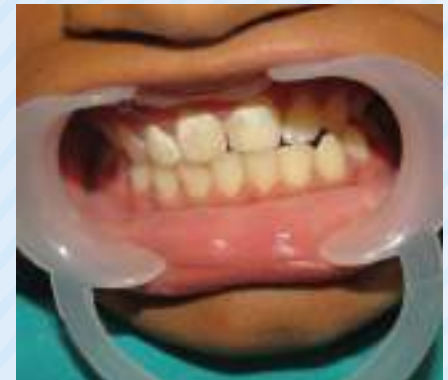

Space Maintainers

■ Transpalatal Arch



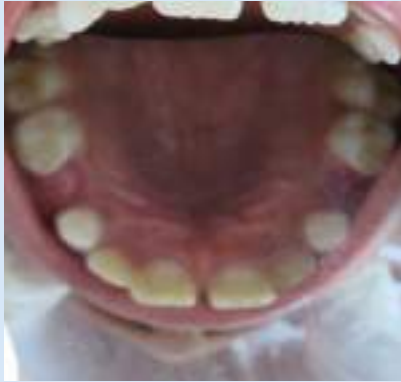

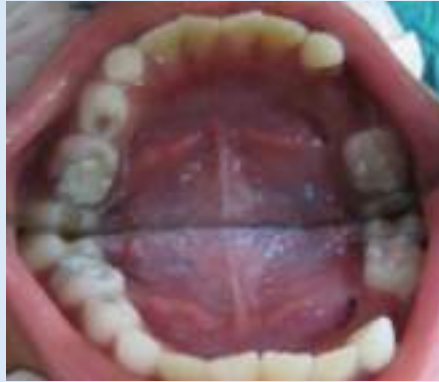

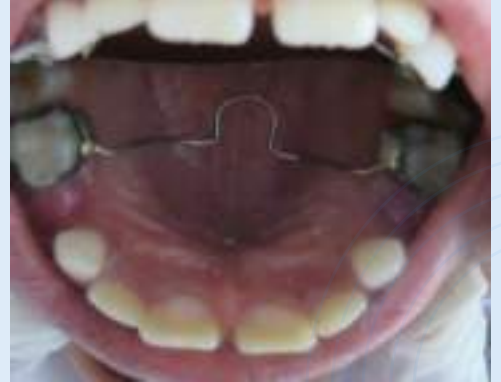

■ Nancepalatal Arch



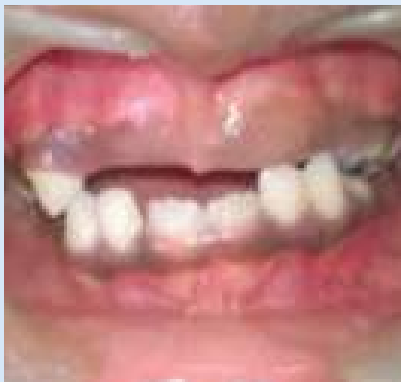

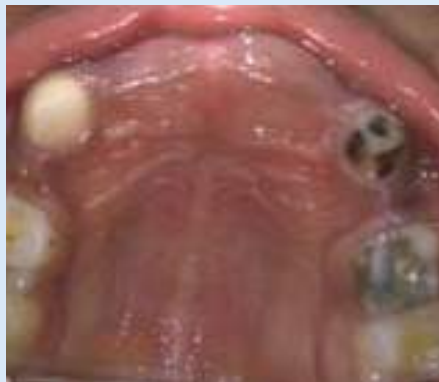

■ Lingual Arch



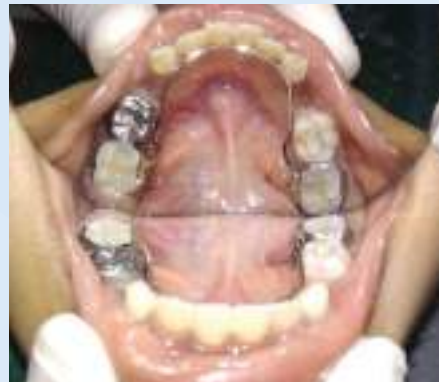

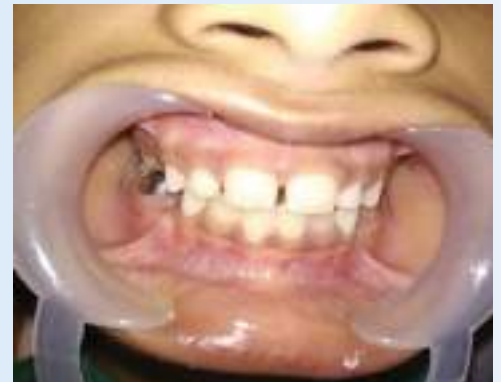

■ Band and Loop space maintainer

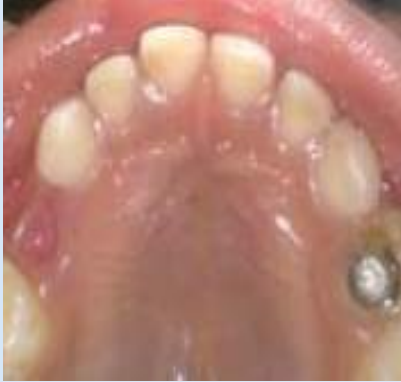

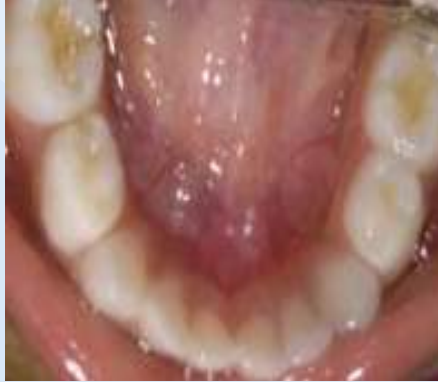

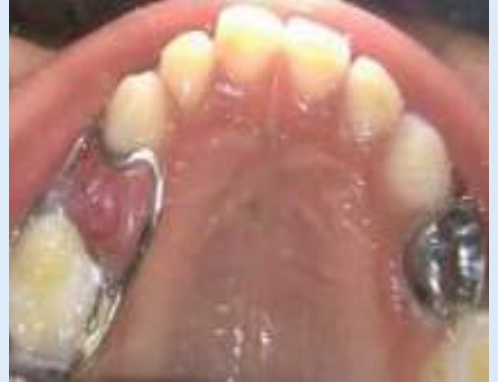

■ Functional space maintainers



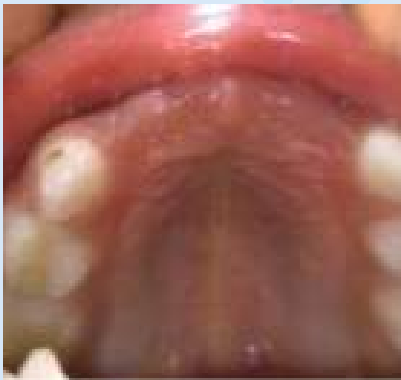

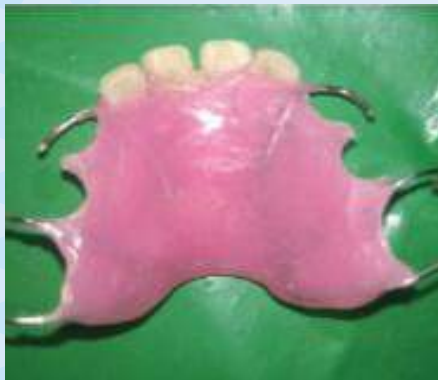

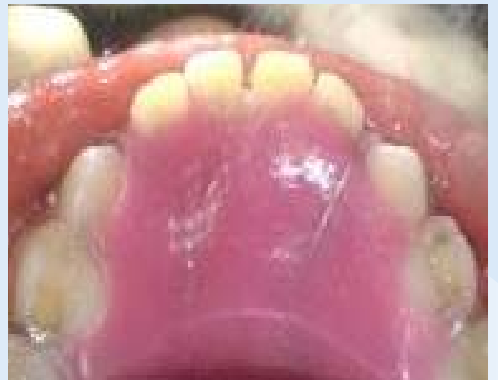

Crossbite Corrections

Fixed Hawleys with Jackscrew



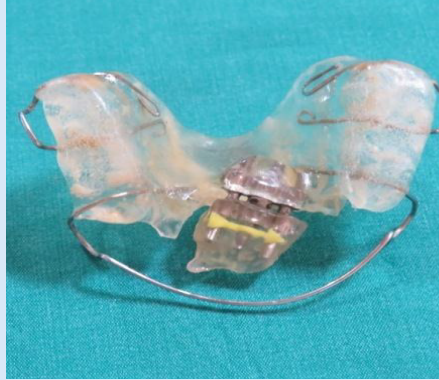

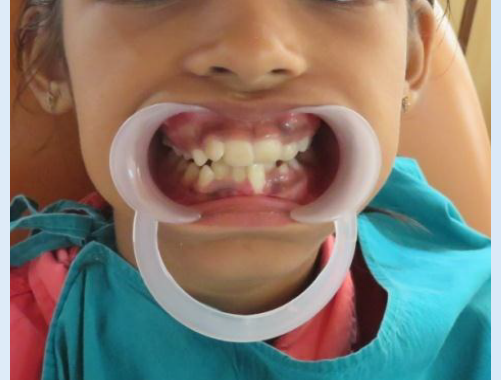

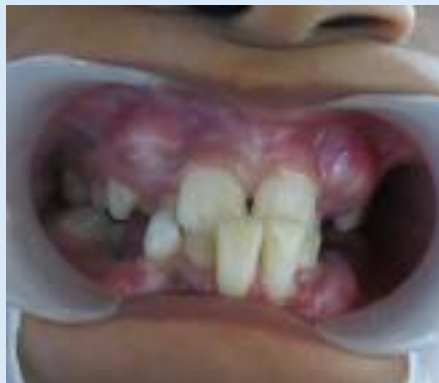

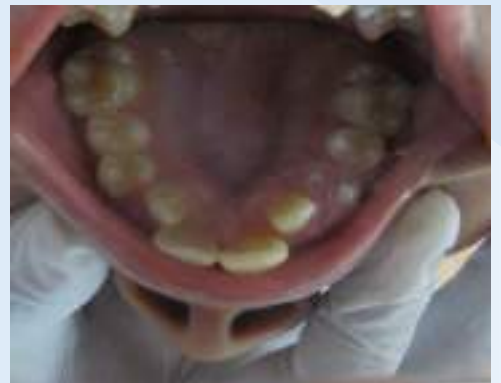

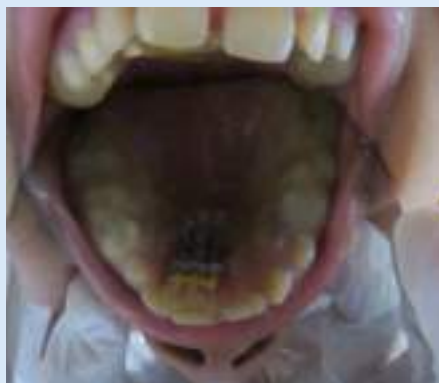

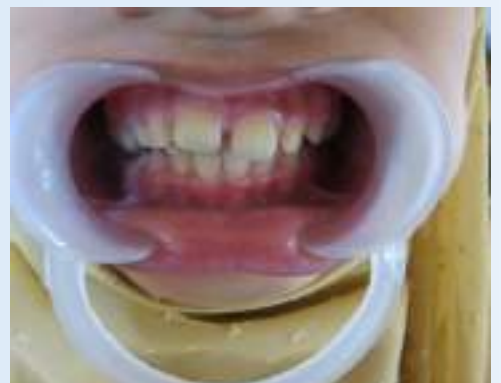

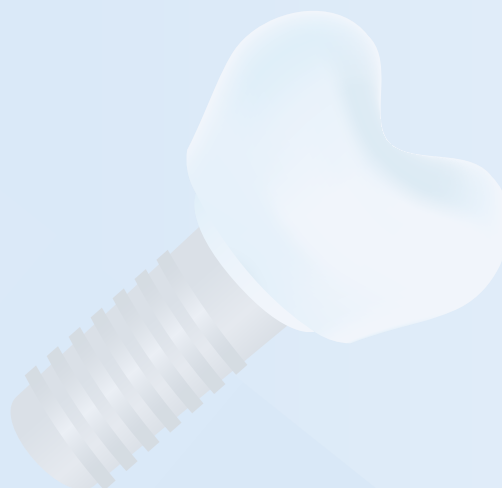

Full Mouth Rehabilitation

■ Baby Imran



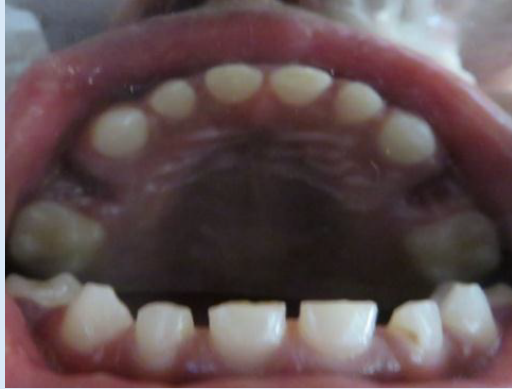

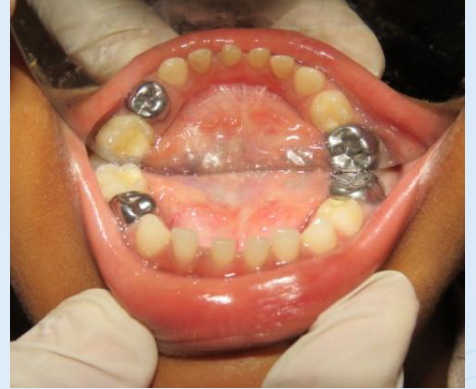

■ Baby Nashua



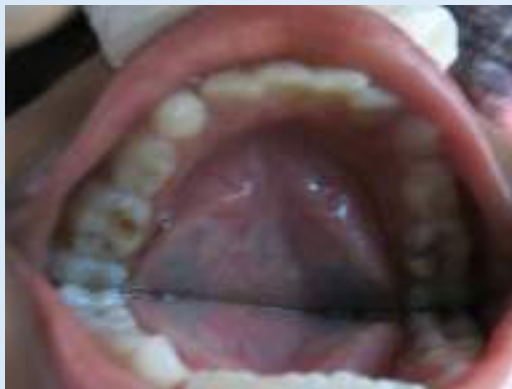

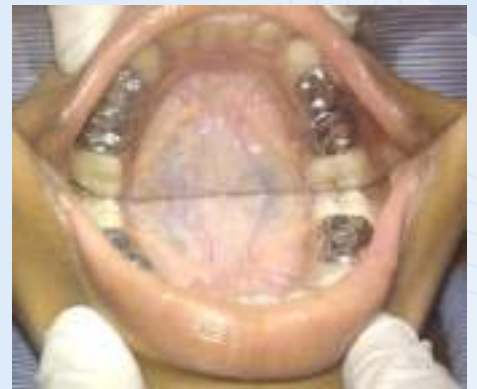

■ Baby Keerthana



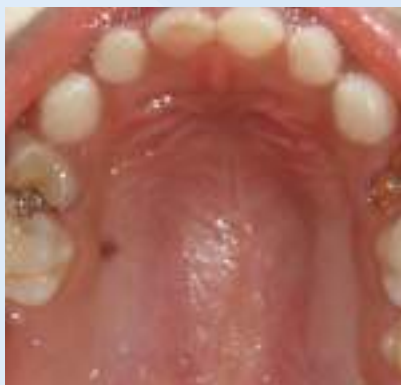

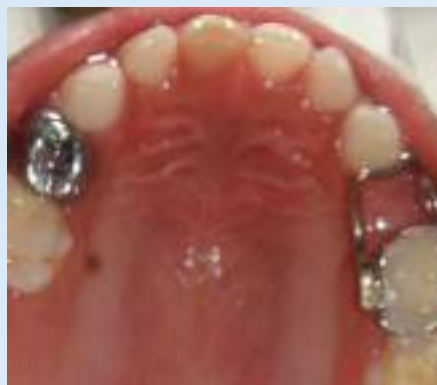

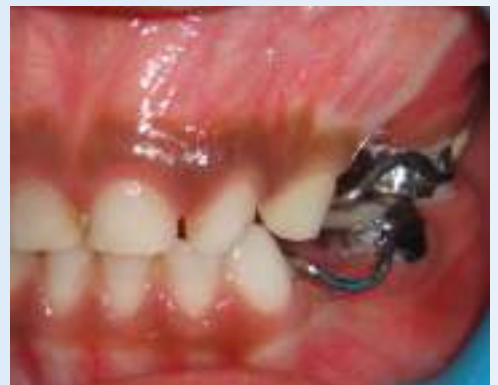

■ Baby Angelina



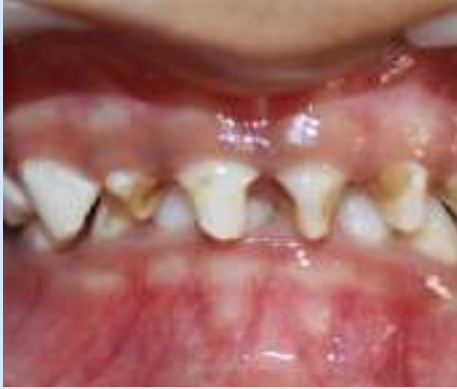

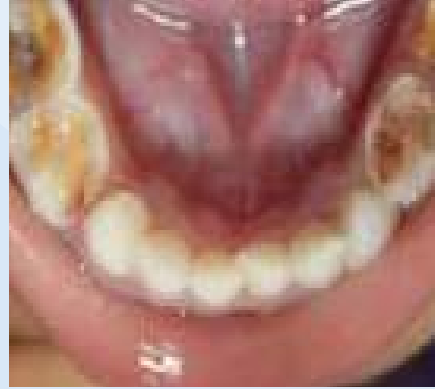

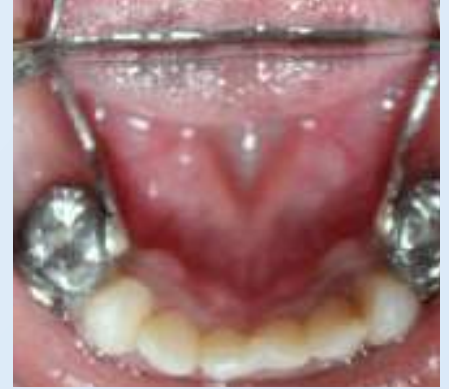

■ Baby zahra



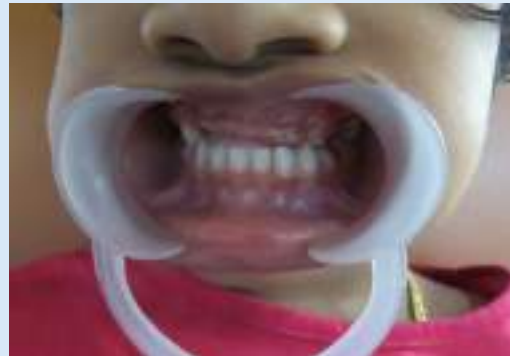

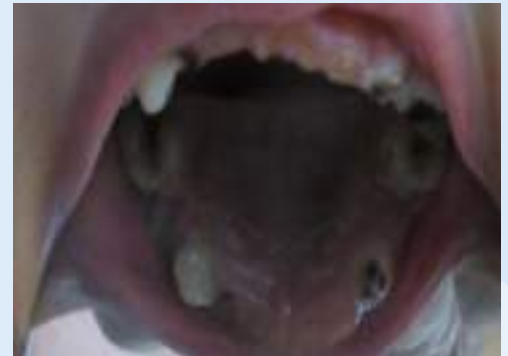

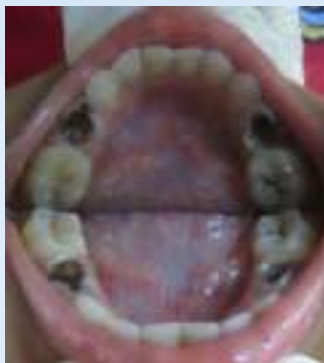

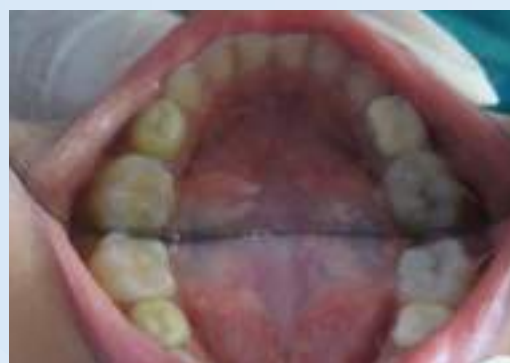

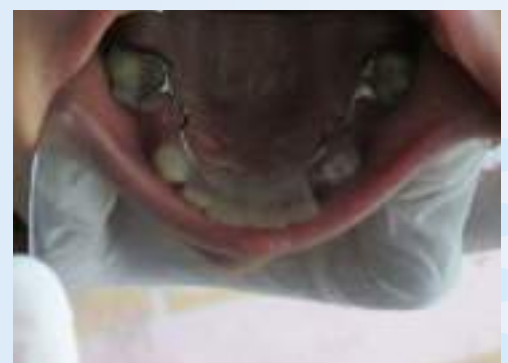

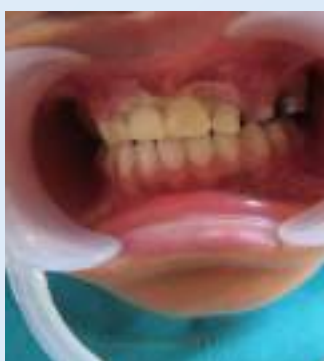

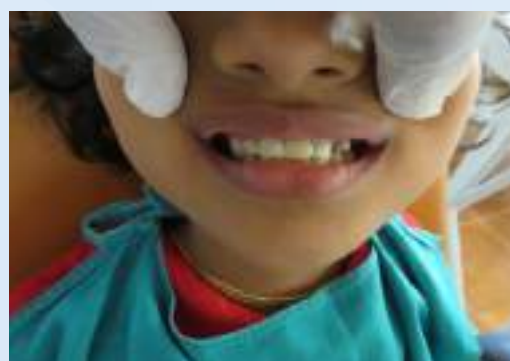

Habits

■ Thumb sucking Habit



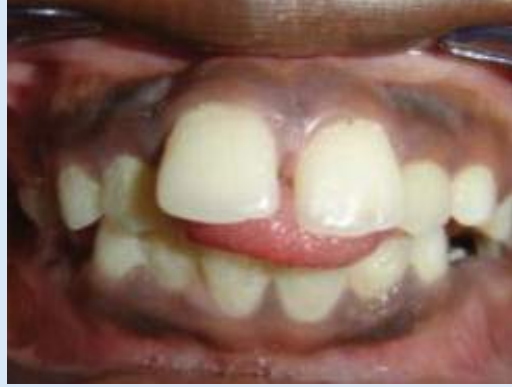

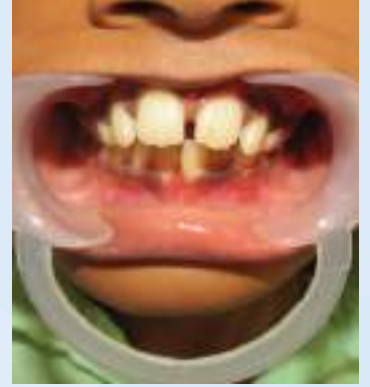

■ Mouth breathing Habit



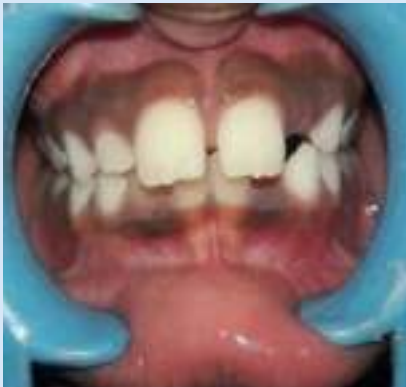

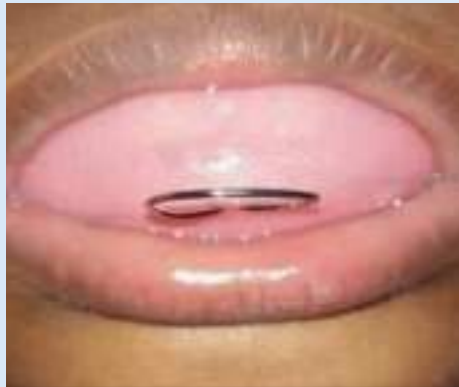

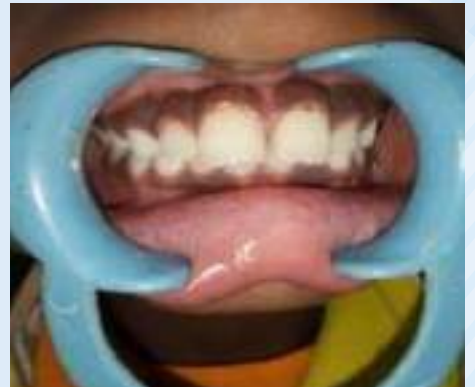

Laser Dentistry

■ Ankyloglossia



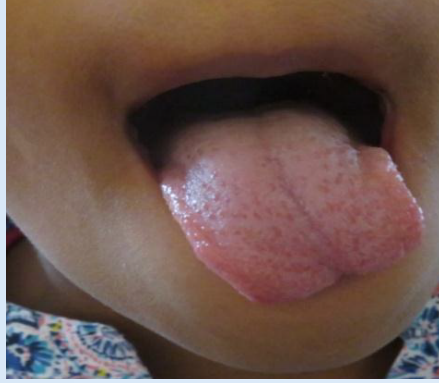

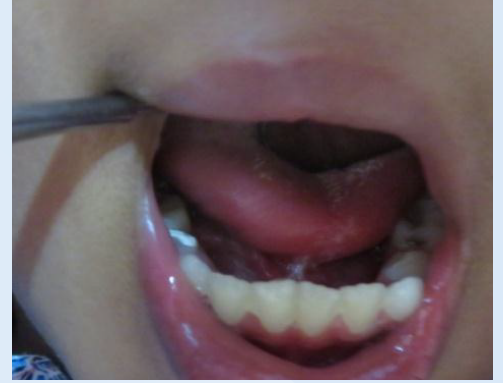

■ Maxillary labial frenum



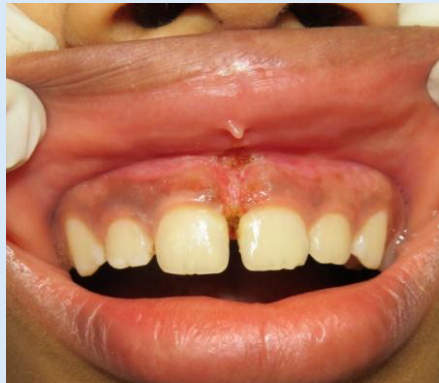

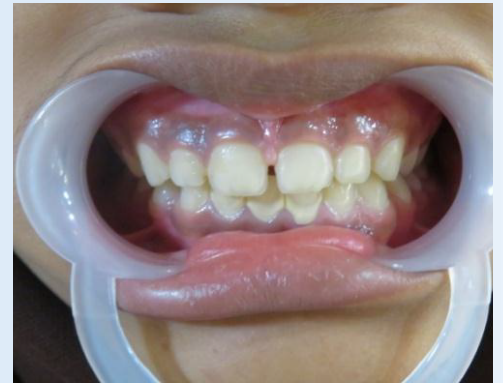

Supernumerary Teeth

■ Mesiodens



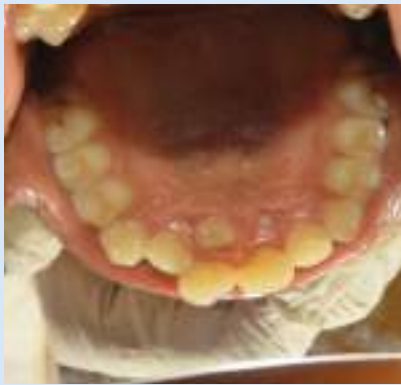

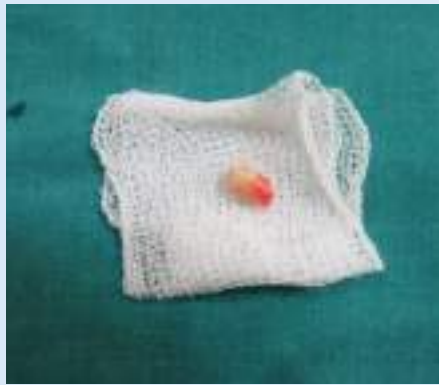

■ Riga Fede/Natal Teeth

